## Multi-Ethnic Study of Atherosclerosis Exam 2 Wesa Ultrasound IMT

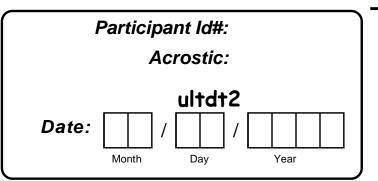

1 Results of carotid IMTprogressive examination (20 seconds of right common carotid dynamic acquisition):  mtcmp2  Done → Skip to #3  Incomplete  Not Done → Complete Question 2 and skip to end  Reason Progression examination was incomplete or not done:  Captime/staff/room constraints Examinee refused/uncooperative	O None available img1ev2 O Device malfunction - not available O Landmarks could be identified  O All img1Lm2 O In part (some identified but not all) O None  O Quality of Exam 1 image
O Examinee refused/uncooperative O Examinee physically unable O Other: imttxt2  Tape# tape1id2  VCR Start Time Hr Min Sec	<ul> <li>Excellent</li> <li>Very good img1qL2</li> <li>Satisfactory</li> <li>Poor</li> <li>Quality of current examination</li> <li>Excellent</li> <li>Very good imtqL2</li> <li>Satisfactory</li> </ul>
imthr2 imtmn2 imtsec  5 Were right CCA Doppler blood flow signals detectable?  imtrsig2 O Yes O No  6 Pulse wave measurements (cm/s)  imtrfl2 cm/s	Quality of current examination  Systolic Diastolic Pulse  imtsys2 imtdia2 imtpul2  Check if right arm used for blood pressure (only if left arm cannot be used)  Reminder be sure Question #1 has been completed
Reviewer ID#: imtrid2	Data Entry ID#: imtdid2

5777215048